Friday, September 23, 11



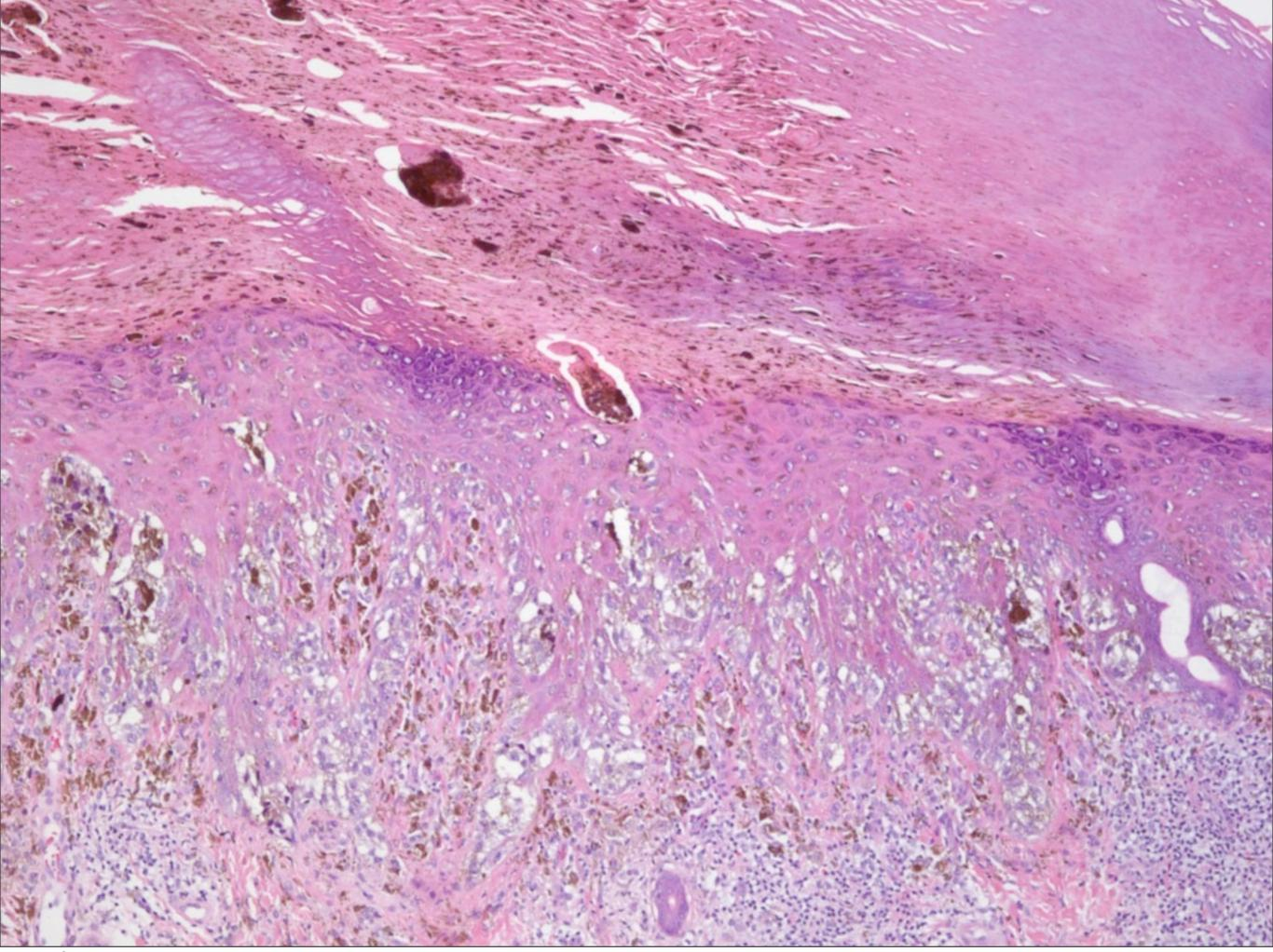

Friday, September 23, 11



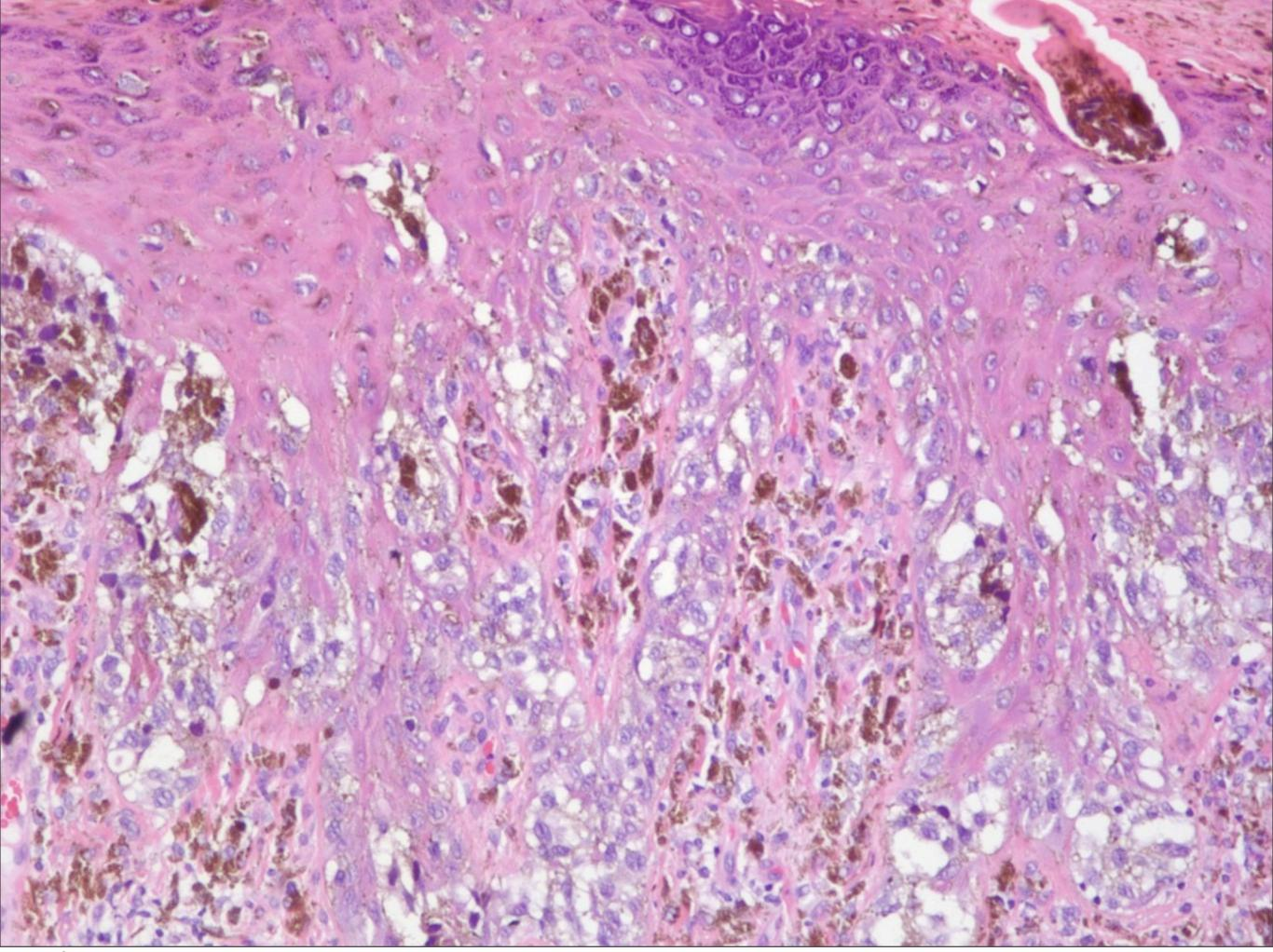

Friday, September 23, 11



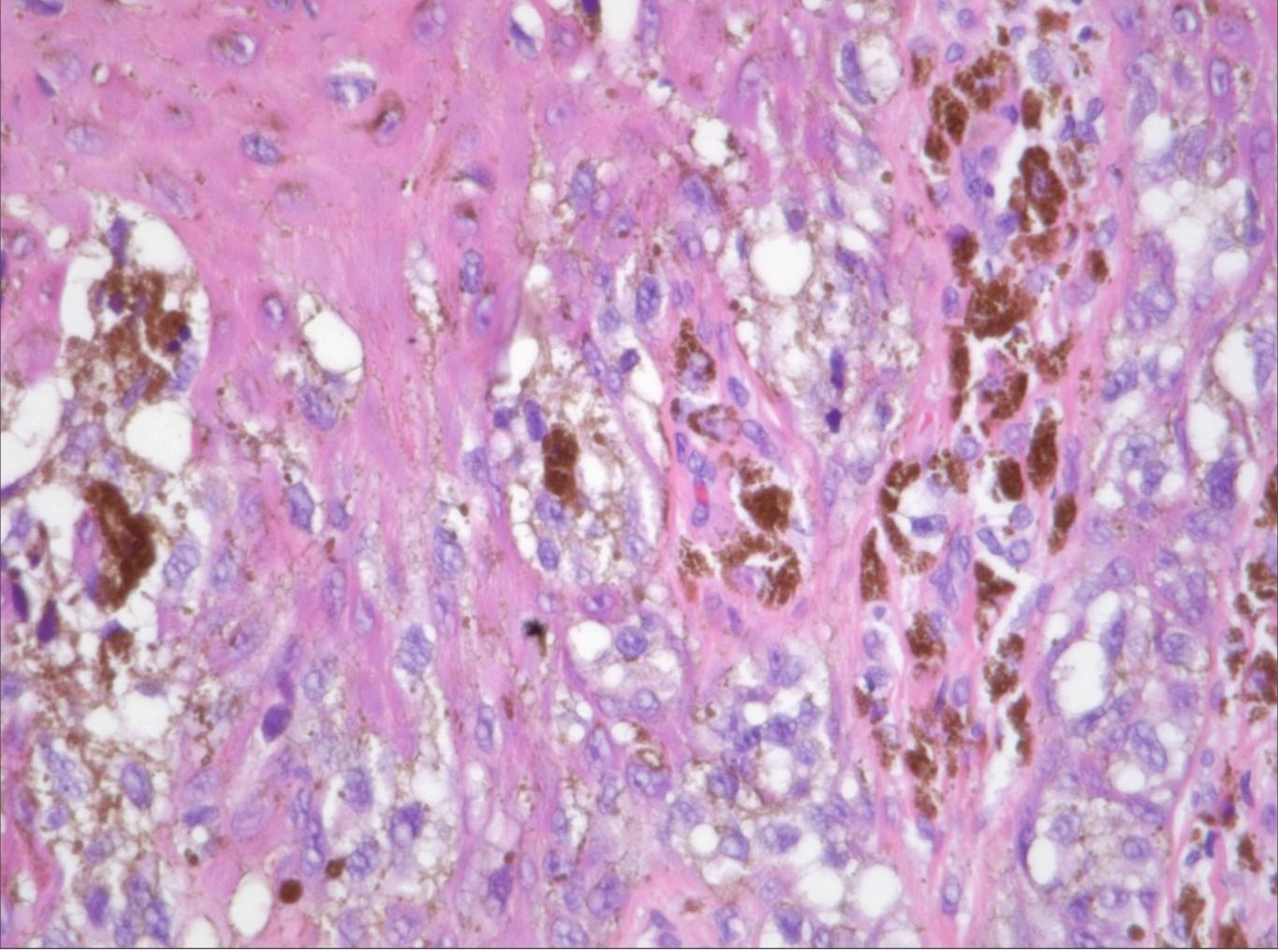

Friday, September 23, 11



